ORUGANTI RAJAIAH

10/10/2020 11:25:35

55 Years

Male

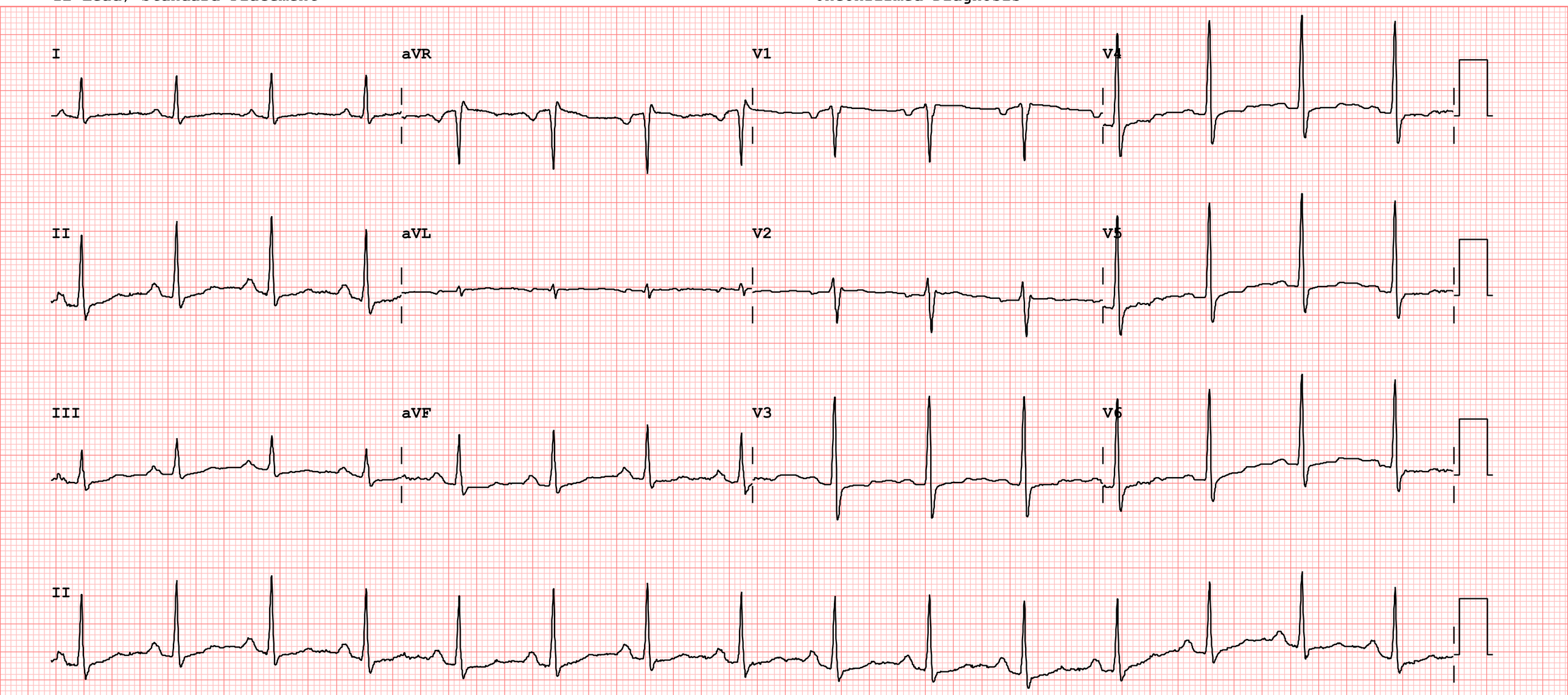
SRINIVASA HEART CENTRE,HNK,WGL.

Rate	90	. SINUS RHYTHM	normal P axis, V-rate 50- 99
RR	667	. PROBABLE LEFT ATRIAL ENLARGEMENT	P >50mS, <-0.10mV V1
PR	178	. BORDERLINE T ABNORMALITIES, ANTERIOR LEADS	T flat or neg, V2-V4
QRSD	94	. PROLONGED QT INTERVAL	QTc >500mS
QT	463	. BASELINE WANDER IN LEAD(S) III,V6	
QTcB	567		
QTcF	530		
--AXIS--			
P	65		
QRS	58		
T	84		

- ABNORMAL ECG -

12 Lead; Standard Placement

Unconfirmed Diagnosis



Device:

Speed: 25 mm/sec

Limb: 10 mm/mV

Chest: 10.0 mm/mV

F 60~ 0.15-150 Hz

100B CL

P?